

Papilledema

Yonatan Glazer

3rd year student, 4 year program, TAU

Sheba Medical center, Pnimit B

Normal Optic Disc



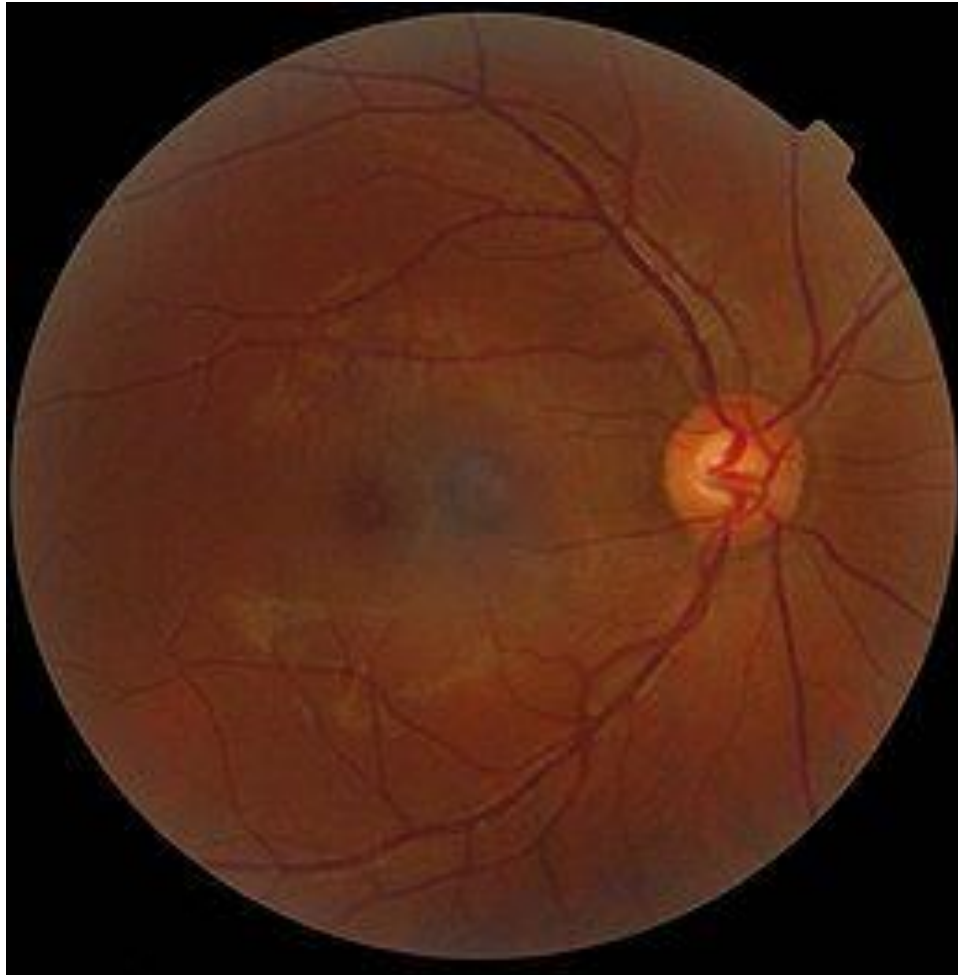

Papilledema – Optic Disc Swelling



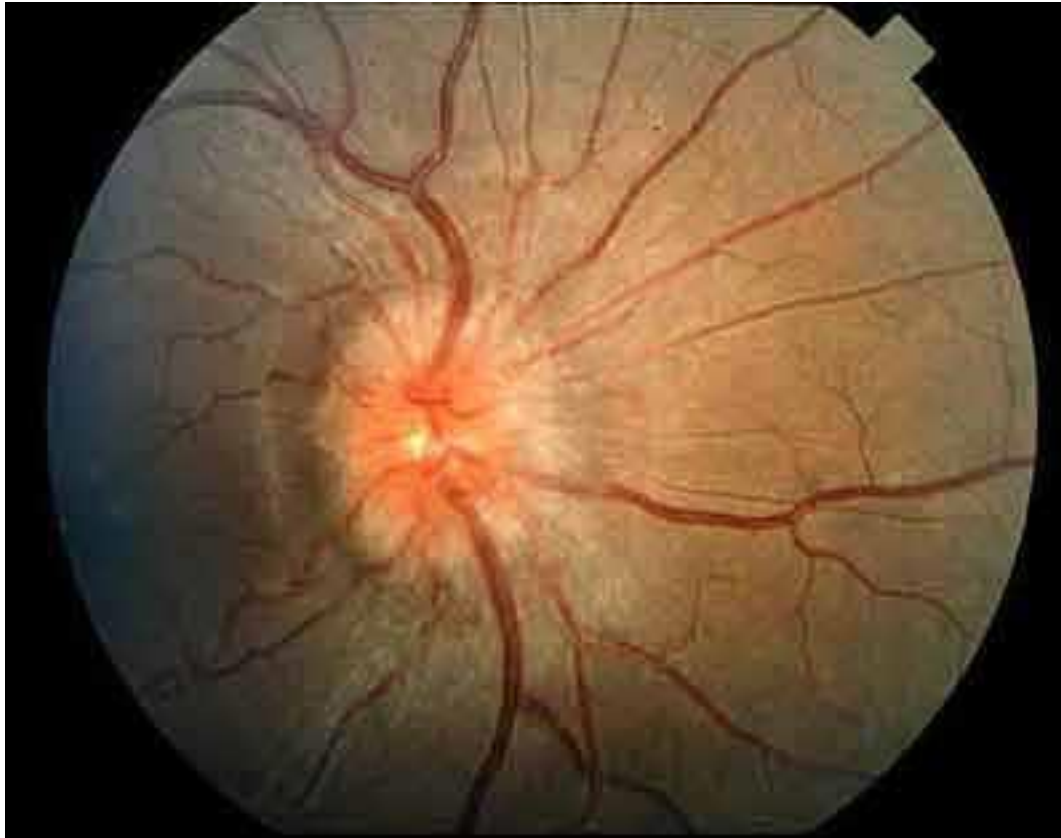

Thank you!

